By the Numbers



GA is an advanced form of age-related macular degeneration (AMD) that can cause irreversible vision loss.¹

A bigger burden than you may realize

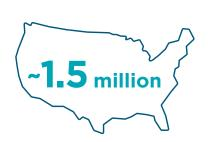

people in the United States are currently affected by GA²

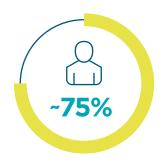

of people with GA in the United States are believed to be undiagnosed³

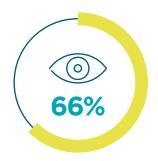

of eyes with GA may become blind or severely visually impaired without treatment⁴

Anyone can be affected

These risk factors increase the likelihood of GA, but it can occur in any patient:

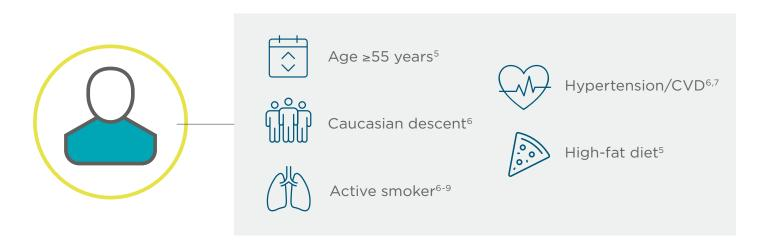



Patients lose more than just vision

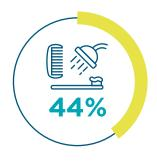

require assistance with daily activities¹⁰

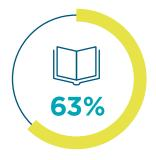

report difficulty reading¹¹

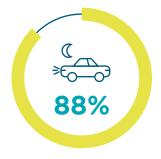

lose confidence driving at night¹⁰

Impacts patients faster than you think



In 1.6 years after diagnosis, 67% of people with GA lose their ability to drive 12

Extrafoveal lesions can progress to foveal involvement in 2.5 years¹³



2 years after enrollment in a GA study14:

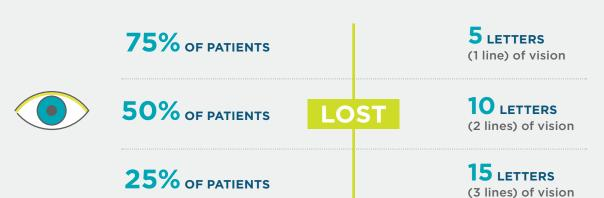





Scan here to find more resources created in partnership with the eye care community or visit seeGAdifferently.com/info

CVD=cardiovascular disease.

References: 1. Boyer DS, Schmidt-Erfurth U, van Lookeren Campagne, Henry EC, Brittain C. The pathophysiology of geographic atrophy secondary to age-related macular degeneration and the complment pathway as a therapeutic target.

Refina. 2017;37(5):819-835. 2. Laffe GI, Westby K, Csalvy KG, et al. Doththalmology. 2021;128(9):576-586. S. 10VIA Medical Claims (Dx) Data Jan '20 – Dec' Zh: 24 Months. 4. Colijn JM, Liefers B, Joachim N, et al. Enlargement of geographic atrophy from first diagnosis to end of life. JAMA Ophthalmology. 2012;139(7):743-750. 5. Flaxel CJ, Adelman RA, Bailey ST, et al. Age-related macular degeneration Preferred Practice Pattern". Ophthalmology. 2012;12(17):97-P65. 6. Veililla S, Garcia-Medina JJ, Garcia-Layana A, et al. Smoking and age-related macular degeneration: review and update. J Ophthalmol. 2013;2013;895147. 7 Hob; EG, Strauss EC, Schmitz-Valckenberg S, van Lookeren Campagne M. Geographic atrophy: clinical features and potential therapeutic approaches. Ophthalmology. 2014;12(5):1079-1091. 8. Heesterbeek TJ, Lores-Motta L, Hoyng CB, Lechanteur YTE, den Hollander AI. Risk factors for progression of age-related macular degeneration. Ophthalmic Physiol Opt. 2020;40(2):140-710. 9. Sadda SR, Chakravarthy U, Birch DG, Saurenghi G, Henry EC, Brittain C. Clinical endpoints for the study of geographic atrophy secondary to age-related macular degeneration. Refina. 2016;52(0):1805-1822. 10. Patel PJ, Ziemssen F, Ng E, et al. Burden of illness in geographic atrophy: a study of vision-related quality of life and health care resource use. Clin Ophthalmol. 2020;14:15-28. 11. Singh RP, Patel SS, Nielsen JS, Schmier JR, Rajput Y. Patient-, caregiver-, and eye care professional-reported burden of geographic atrophy: a source and progression of geographic atrophy secondary to age-related macular degeneration. Ophthalmol. Clin Trials. 2019;2(1):1-6. T. Chakravarthy U, Bailey CC, Johnston RL, et al. Characterizing disease burden and progression of geographic atrophy secondary to age-related macular degen



Copyright @ 2023 IVERIC bio, Inc. All rights reserved. US-GA-2300066